#### International Journal of Innovation Scientific Research and Review

Vol. 03, Issue, 02, pp.894-895, February, 2021 Available online at http://www.journalijisr.com





### **CAT SCRATCH DISEASE**

# \*V. Bozhkov, P. Chernopolsky, V. Draganova, Y. Stefanov, D. Chaushev, R. Madjov

Second Department of Surgery, University Hospital "St. Marina" Medical University - Varna, Bulgaria

 $Received\ 30 th\ December\ 2020; Accepted\ 29 th\ January\ 2021; Published\ online\ 28 th\ February\ 2021$ 

#### **ABSTRACT**

Approximately 24,000 people are infected with cat scratch disease (CSD) every year. CSD is caused by the bacteria Bartonella henselae, a gram-negative bacteria most often transmitted to humans through a bite or scratch from an infected cat or kitten. Although CSD is often a benign and self-limiting condition, it can affect any major organ system in the body, manifesting in different ways and sometimes leading to lifelong sequelae. It is a disease that is often overlooked in primary care because of the wide range of symptom presentation and relative rarity of serious complications. It is important for health care providers to recognize patients at risk for CSD, know what laboratory testing and treatments are available, and be aware of complications that may arise from this disease in the future.

Keywords: Bartonella henselae, cat scratch disease, cat scratch fever.

## **INTRODUCTION**

Cat scratch disease (CSD) is a bacterial infection caused by the bacteria Bartonella henselae, a small, slow-growing, fastidious, intracellular, gram-negative bacillus that exists worldwide, transmitted to humans through a bite or scratch from an infected cat or kitten, dogs, foxes and even coyotes in USA.(Loutit JS, 2001) Most patients have a history of a cat scratch or contact. Extension beyond the local site occurs in about 14% of patients, resulting in encephalitis, osteomyelitis, peritonitis, pneumonia, exanthemas, and hepatosplenomegaly.

# **Case Report**

A 34 – year female patient presented at the clinic with a three months' history of weakness, sweating, fever to 38,5° C, heaviness, and pain in the left upper quadrant of the abdomen, weight loss about 30 kg. for a year and a half. There was a history of contact with cats but no bites or scratches. During the last year serological tests for leishmaniasis, tuberculosis, and hydatid disease are made. The results are negative. Laboratory tests included a white blood cell count 17,25 x10°/ l; Hb - 85gr/l.; Hct - 0,25; Platelet count- 452 x10°/ l. serological tests - Mycoplasma pneumoniae lgG - 0,71; Chlamidia trachomatis lgG - 0,27; Chlamidia trachomatis lgA - 0,50; Borrelia burgdorferi lgM - 0,49 reference values N < 1.

CT scan was performed – hepatosplenomegaly liver 233/181mm., spleen 163mm. fig1. multiple focal hypoechoic lesions in the spleen fig.2 lymphadenopathy in the regions of the aorta, lwer caval vein, mesentery vessels inguinal lymphadenopathy biggest sized 20mm.fig.3

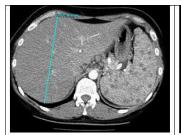

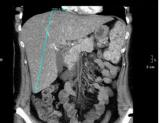

fig.1 CT of abdomen - hepatomegal

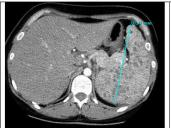

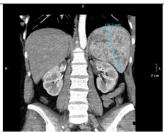

Tig. 2 of or abstract

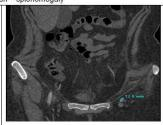

fig.3 CT of abdomen- aortal and inguinal lymphadenopathy.

Intraoperative findings – spleen sized up to 20 cm. adhesions to the omentum stomach and the tail of the pancreas. fig4. Splenectomy with distal pancreatectomy was performed.

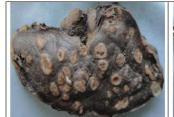



fig. 4 spleen – multiple abscesses up to 1см

Associate Professor, Second Department of Surgery, University Hospital "St. Marina" Medical University – Varna, Bulgaria.

<sup>\*</sup>Corresponding Author: Vasil Bozhkov, MD, PhD,

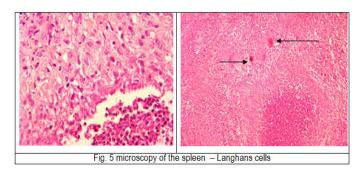

The path histological finding presented various sized granulomas: the small ones with central necrosis and gigantic cell Langhans type; the big ones are presented with central necrosis with abscesses fig.5. Recovery and therapy with Metronidazol 3x1fl. and Cefazoloin 3x2 gr. for five days. Six months follow – up to the patient – without complaints. Serological tests repeated – antibodies against Bartonella henselae – IgG past medical history for feline disease.

## **DISCUSSION**

Splenomegaly occurs in less than 10% of patients (Loutit JS, 2001) and was first described by Inglis and Tonge in 1950. (Inglis and Tonge, 1950; Vanlemmens *et al.*, 1995) it has been associated with erythema nodosum" and hepatomegaly. (Bitterman and Cohen, 1985; Inglis and Tonge, 1950; Greenbaum *et al.*, 1988; Hadfield *et al.*, 1985; Kinlaw, 1954; Korbitz, 1954; Rocco *et al.*, 1985; Winship,1953) and occurs most commonly in children younger than 15 years of age.(Inglis and Tonge, 1950; Greenbaum *et al.*, 1988; Hadfield *et al.*, 1985; Winship, 1953) Approximately 24,000 people are infected each year in the United States with CSD (Loutit JS, 2001). Only in two of the cases reported with hepatosplenomegaly there is lack of cat. There are common signs in the past medical history and in the clinical symptoms in the literature case – reports described:

- presence of a pet cat;
- scars from scratching or biting;
- lymphadenopathy of non-infectious process or malignancy;
- clinical presentation during two three weeks;

According to Greenbaum et al. the CT - scan images are infrequent and usually the description is "some small defects" B. henselae is difficult to isolate in human blood and tissue, although it is easy to isolate in the blood of cats. (Rocco et al., 1985) Although further studies are warranted. B. henselae has also been identified in Ixodes ticks from North America, Europe, and Asia.(Giladi et al., 2005) B. henselae is most often transmitted from cats to humans via a scratch or bite through a break in the skin, but can also be transmitted to humans via a bite from an infected flea. Multiple outbreaks within a family have been documented; however, there is no documentation that B. henselae is transmitted from person to person. CSD is typically a self-limiting condition of usually 6 to 12 weeks duration, rare situational manifestations, including optic nerve involvement, which presents as optic neuritis or neuroretinitis, endocarditic inflammatory breast disease, encephalitis, and hematological manifestations such as thrombocytopenic purpura and hemolytic anemia are seen. (Loutit JS, 2001) Ophthalmic manifestations of CSD are usually benign with an excellent prognosis for visual recovery. (Gray et al., 2004)

#### conclusions

- CSD is more frequent disease. The main cause for this is increase the number of pet and from the other side the new serological tests.
- 2. The atypical clinical symptoms, are associated with hematological or the nervous system. Involvement of the organs in the abdomen have been reported increasingly.
- 3. The exact diagnosis and successful treatment depends on the interdisciplinary collaboration between microbiologists, immunologists, surgeons and pathologists.

### **REFERENCES**

- 1. Bitterman H, Cohen L: Retroperitoneal lymphadenopathy in cat scratch syndrome. Harefuah 108:21-23, 1985
- 2. Inglis JA, Tonge JI: A disease with visceral granulomatous lesions of unknown etiology. Med J Aust 1-433-436, 1950.)
- Giladi M, Maman E, Paran D, et al. Cat-scratch diseaseassociated arthropathy. Arthritis Rheum. 2005;52:3611-3617
- Gray AV, Michels KS, Katsuya Lauer A, Samples JR. Bartonella henselae infection associated with neuroretinitis, central retinal artery and vein occlusion, neovascular glaucoma, and severe vision loss. Am J Ophthalmol. 2004;137:187-189.
- Greenbaum B, Nelson P, Marchildon M, et al: Hemolytic anemia and hepatosplenomegaly associated with cat-scratch fever. J Pediatr 108:428-430, 1986.)
- Hadfield TL, Malaty RH, Van Dellen A, et al: Electron microscopy of the bacillus causing catscratch disease. J Infect Dis 152:643-645, 1985.
- 7. Kinlaw WB: Cat scratch disease: Report of a case presenting hepatosplenomegaly. Conn St Med J 18:960-962, 1954.
- 8. Korbitz BC: Systemic cat scratch disease with hepatosplenomegaly, multiple lymphadenopathy and hepatic dysfunction. Rocky Mt Med J 70:23-27, 1973.
- Loutit JS. Contemporary management of cat-scratch disease. Clin Advisor. 2001:30-35.
- Raoult D, Fournier PE, Drancourt M, et al. Diagnosis of 22 new cases of Bartonella endocarditis. Ann Intern Med. 1996;125:646-652
- Rocco VK, Roman M, Eigenbrodt EH: Cat scratch disease: Report of a case with hepatic lesions and a brief review of the literature. Gastroenterol 8911400- 1406, 1985.
- Vanlemmens R., J.M. Estavoyer, et al. Localisations hépatiques et splédniques de la maladie des griffes du chat. A propos de trois observations. Méd Mal Infect. 1995; 25,577-83
- 13. Winship T: Cat scratch disease in children. C2zn Proc Child Hosp, Washington, DC 9:244-247, 1953.
- 14. Winship T: Cat scratch disease in children. C2zn Proc Child Hosp, Washington, DC 9:244-247, 1953.